



Société Française  
de Cardiologie

Rythmologie - Stimulation cardiaque

**ELECTRA** 

4 - 5 DECEMBRE 2025

HOTEL VILLA MASSALIA,  
MARSEILLE | FRANCE

19<sup>èmes</sup> journées françaises  
pratiques de rythmologie  
& de stimulation cardiaque



# CAS CLINIQUE: TACHYCARDIE SUPRAVENTRICULAIRE

5/12/2025

Stéphane Combes

*scombes@clinique-pasteur.com*



**CP**  
CLINIQUE  
**Pasteur**  
TOULOUSE

**Patient de 50 ans** exploration de palpitations connues depuis 15 ans sans ECG per critique

**ATCD:** aucun

**Traitement:** flécaine LP 200mg arrêté 5 jours auparavant



# ECG Basal



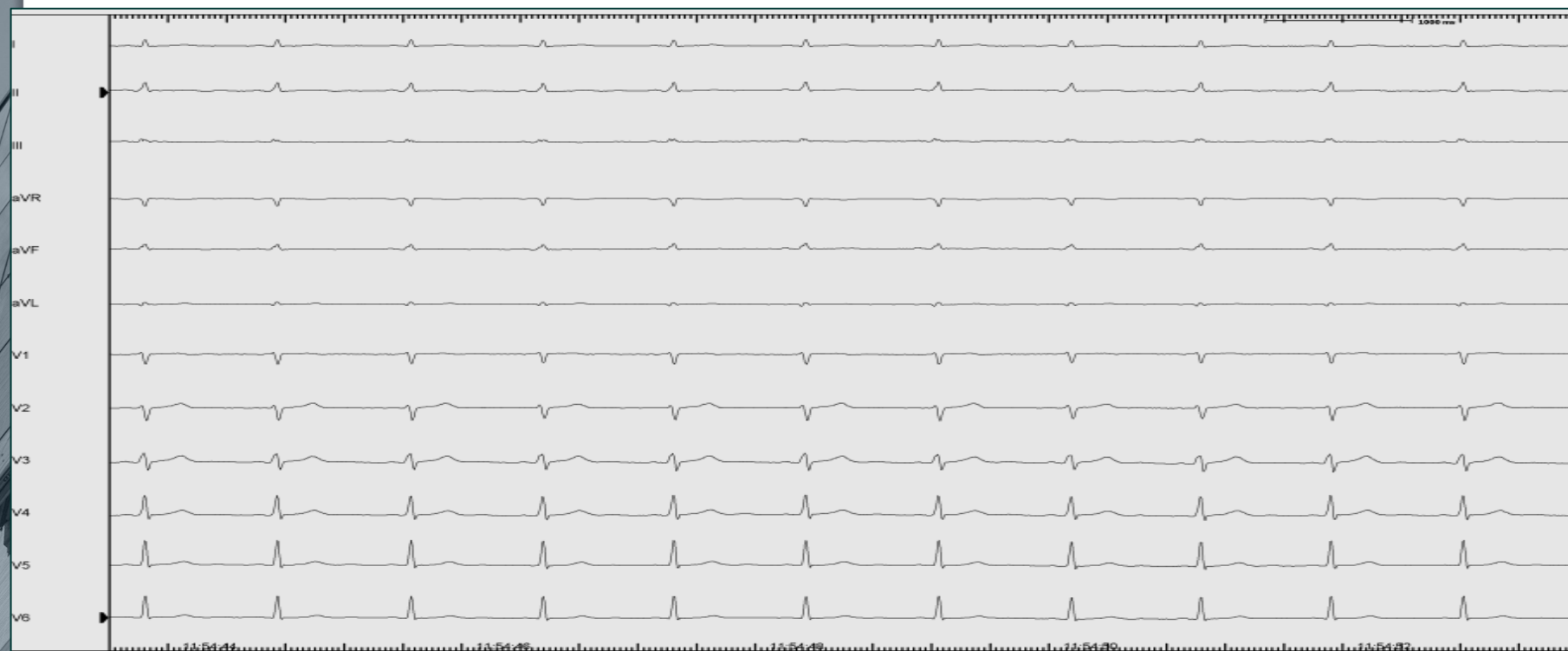

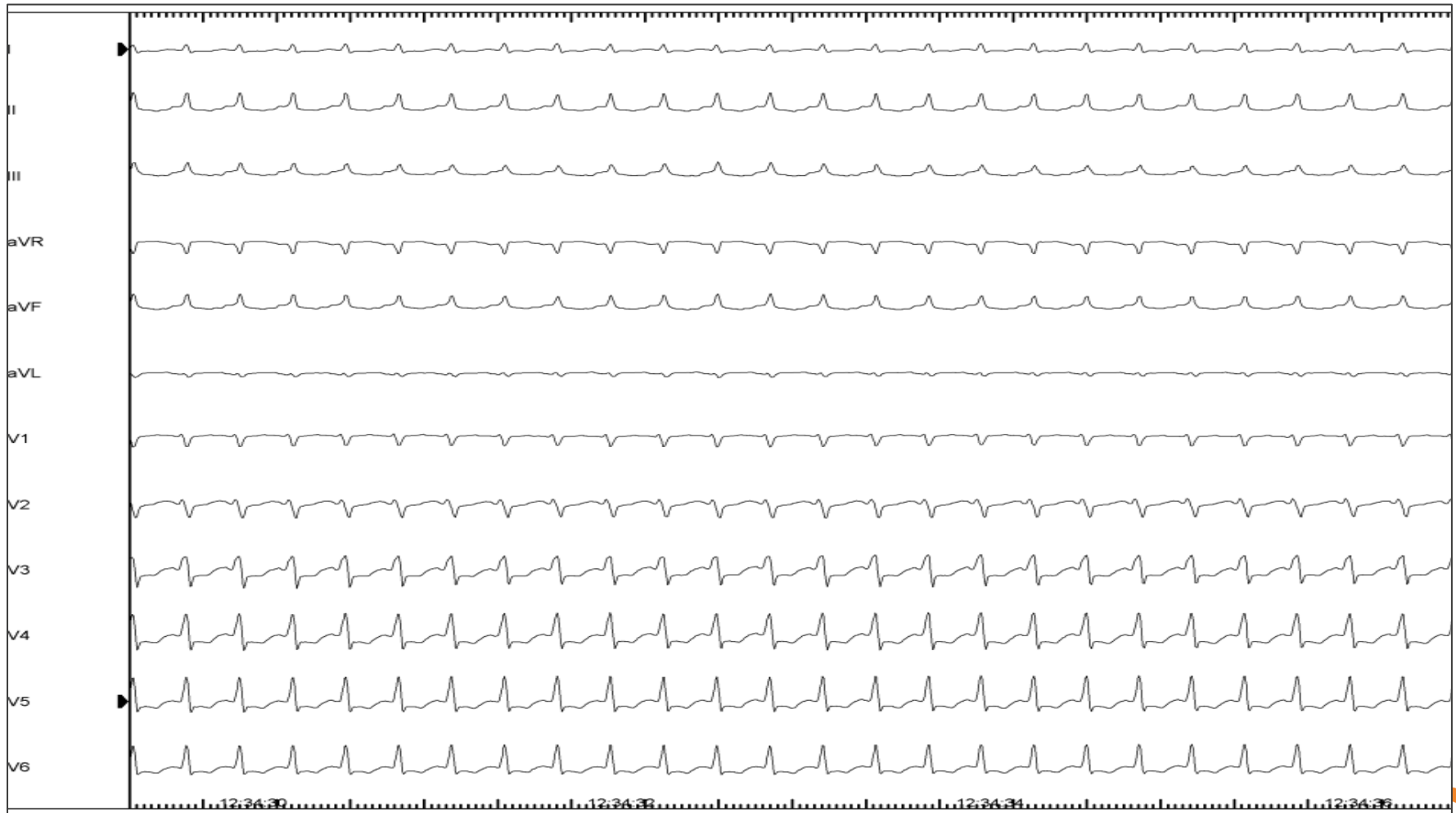

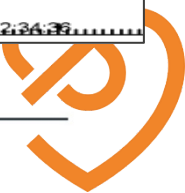

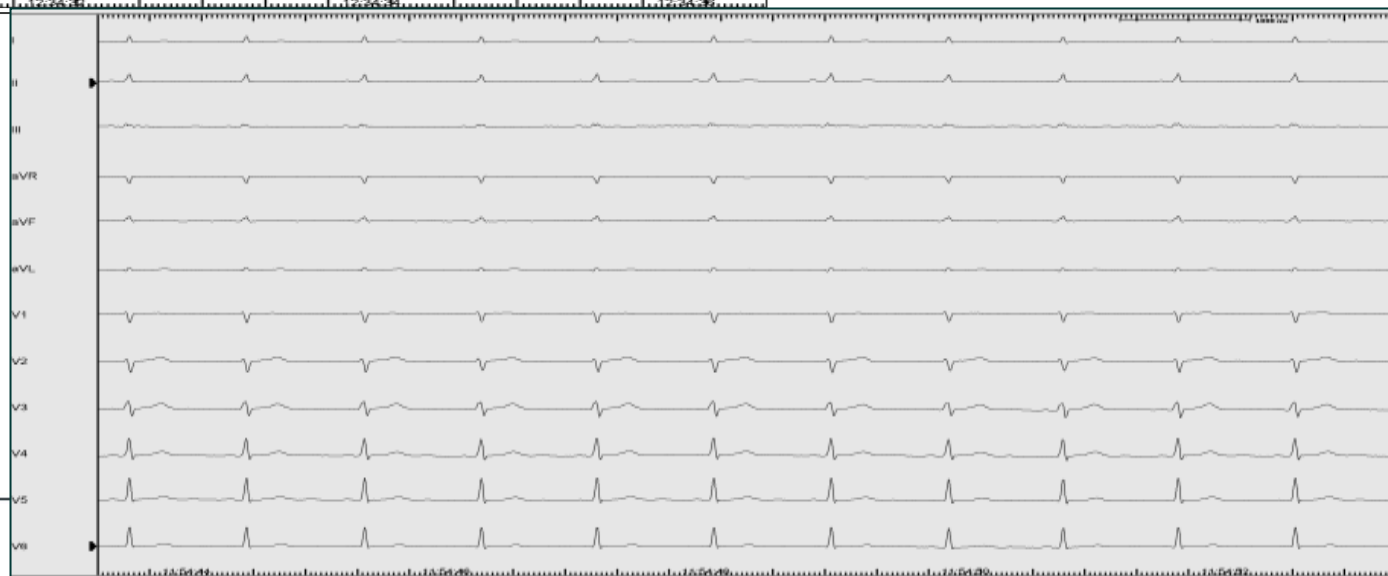

# Démarrage tachycardie



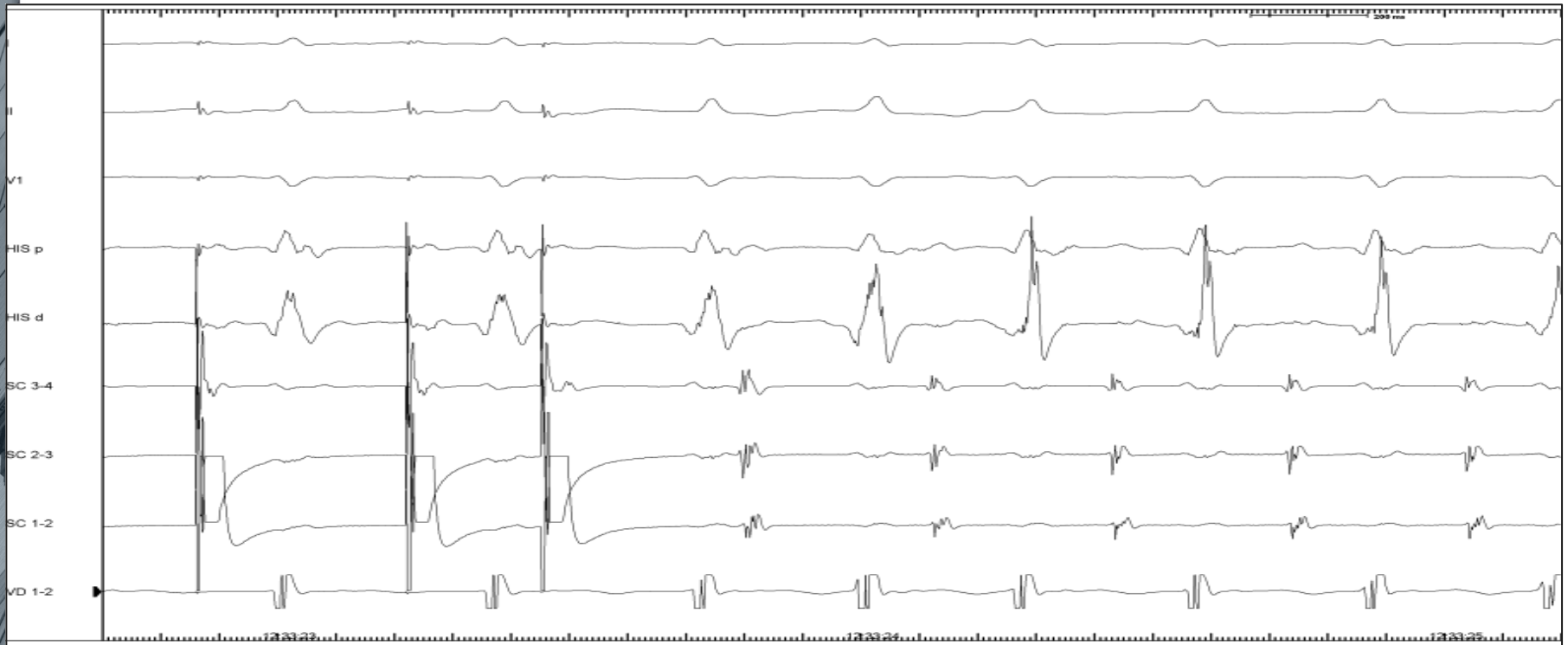

# Stimulation ventriculaire en tachycardie



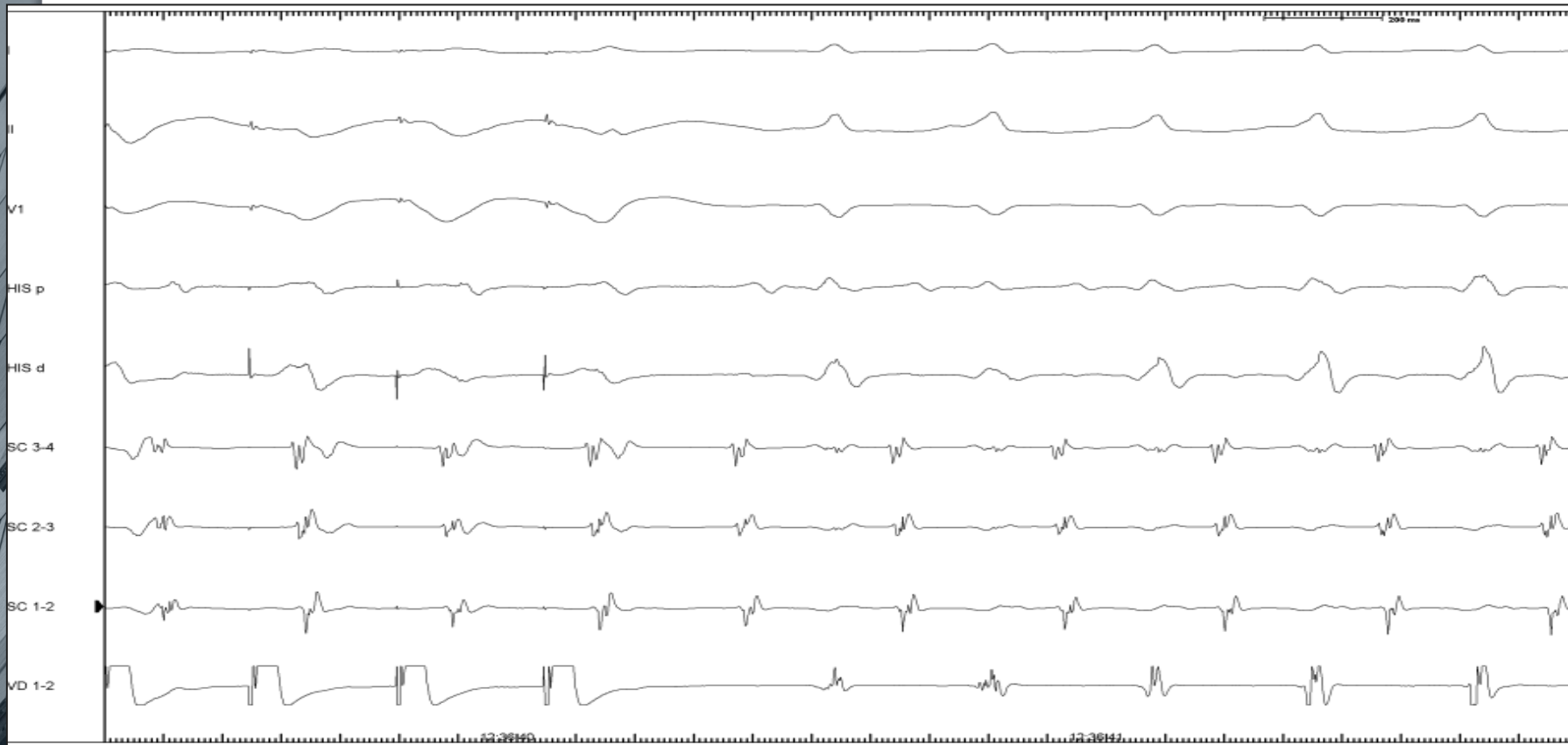

# Stimulation ventriculaire en tachycardie

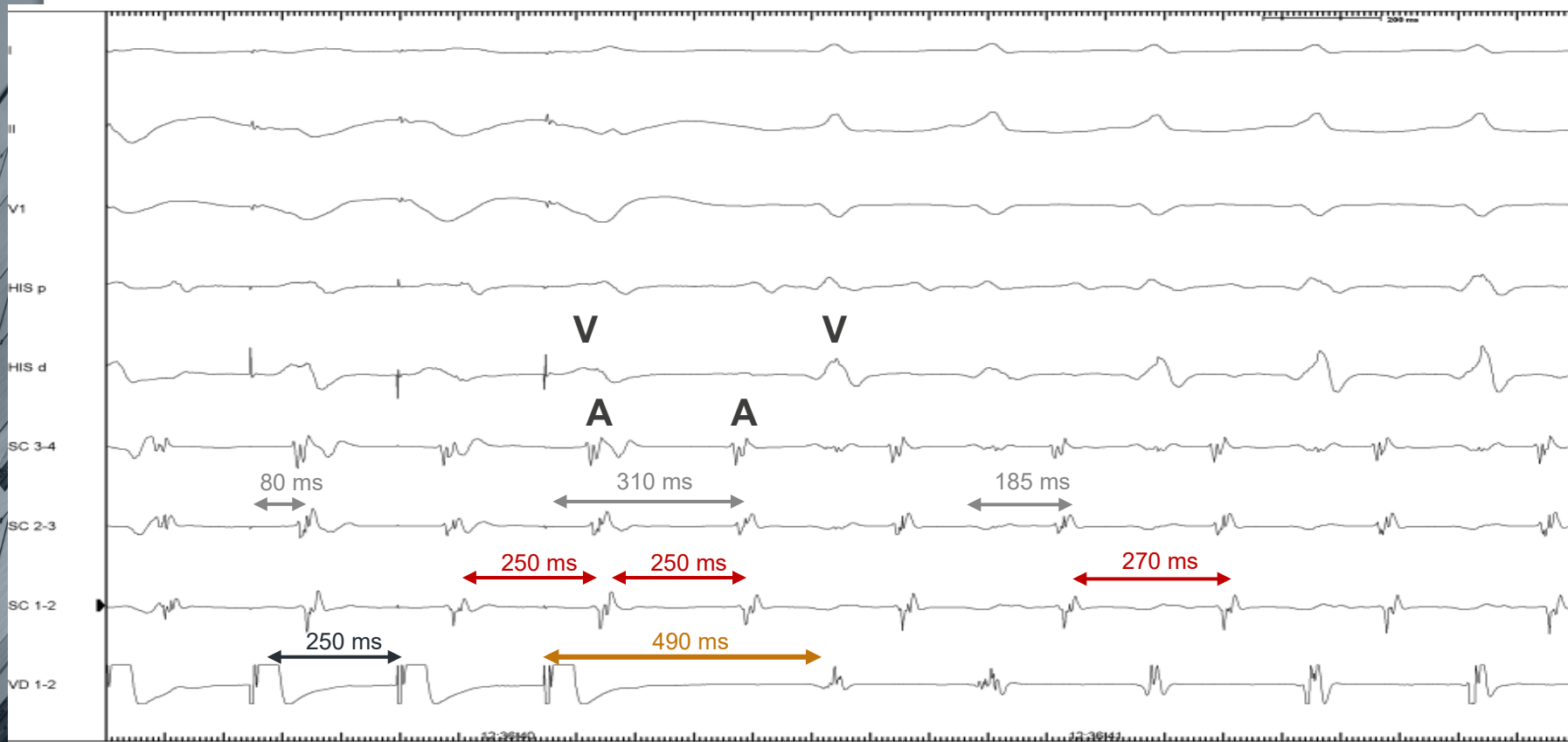

# Stimulation ventriculaire en RS





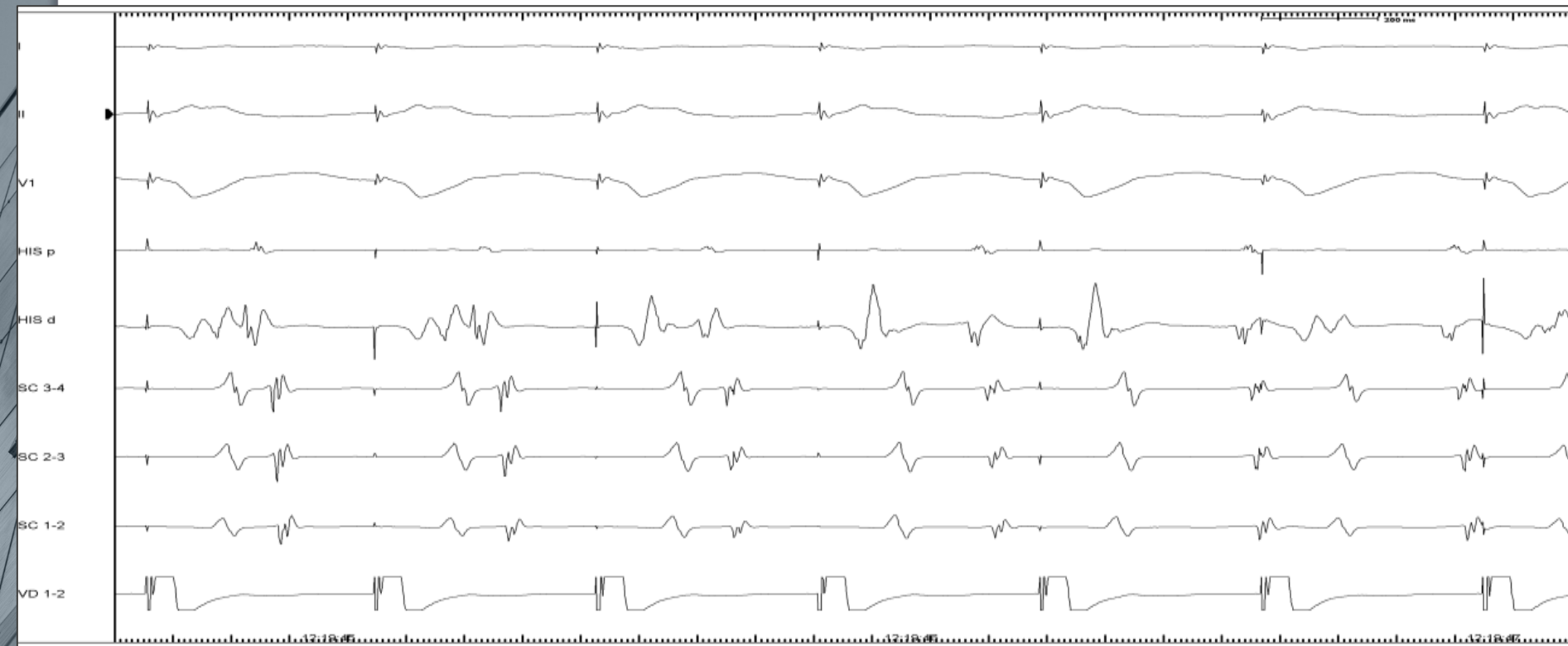

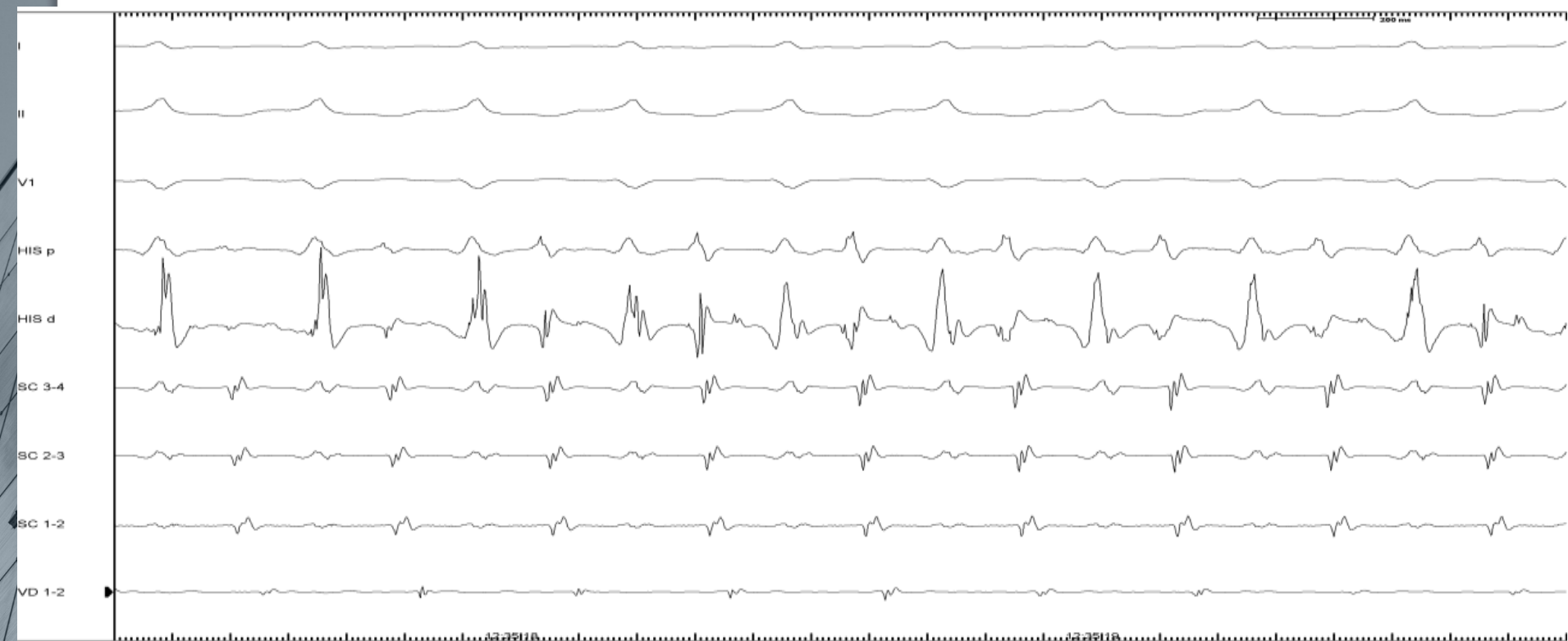

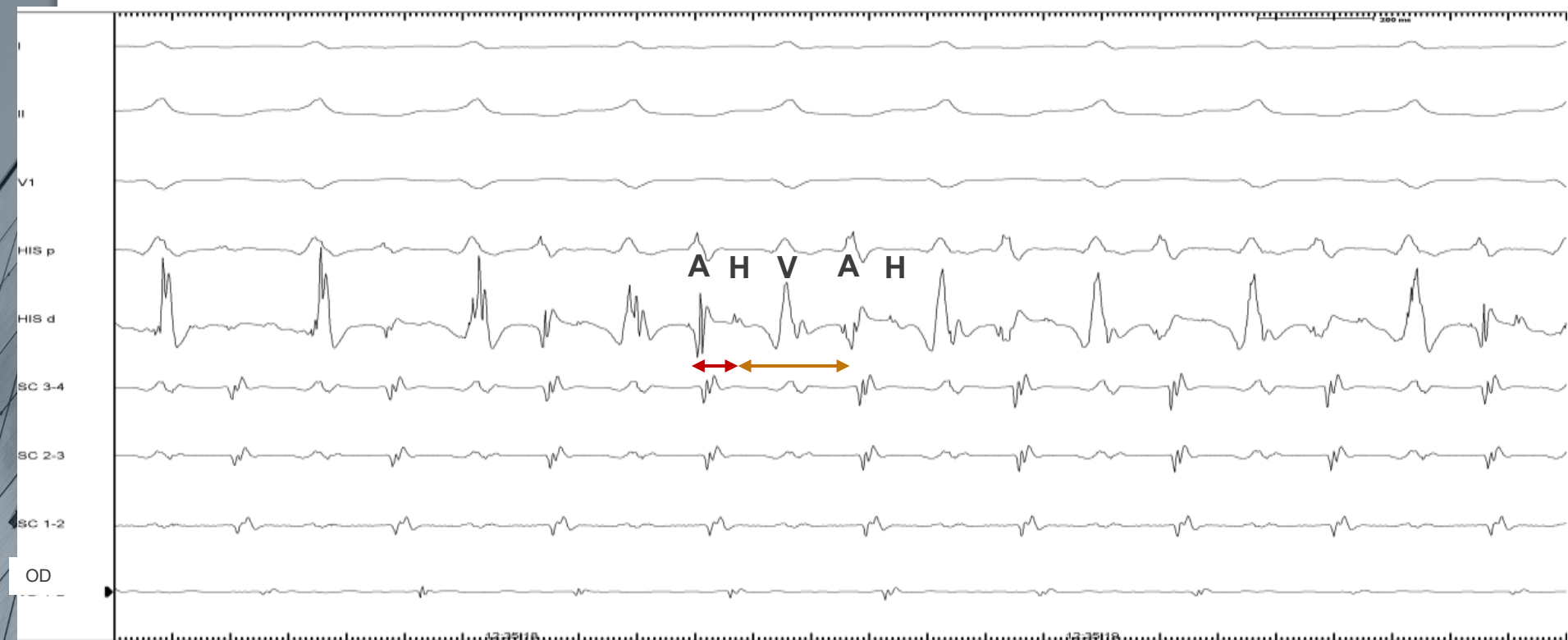

# Quel est votre diagnostic?



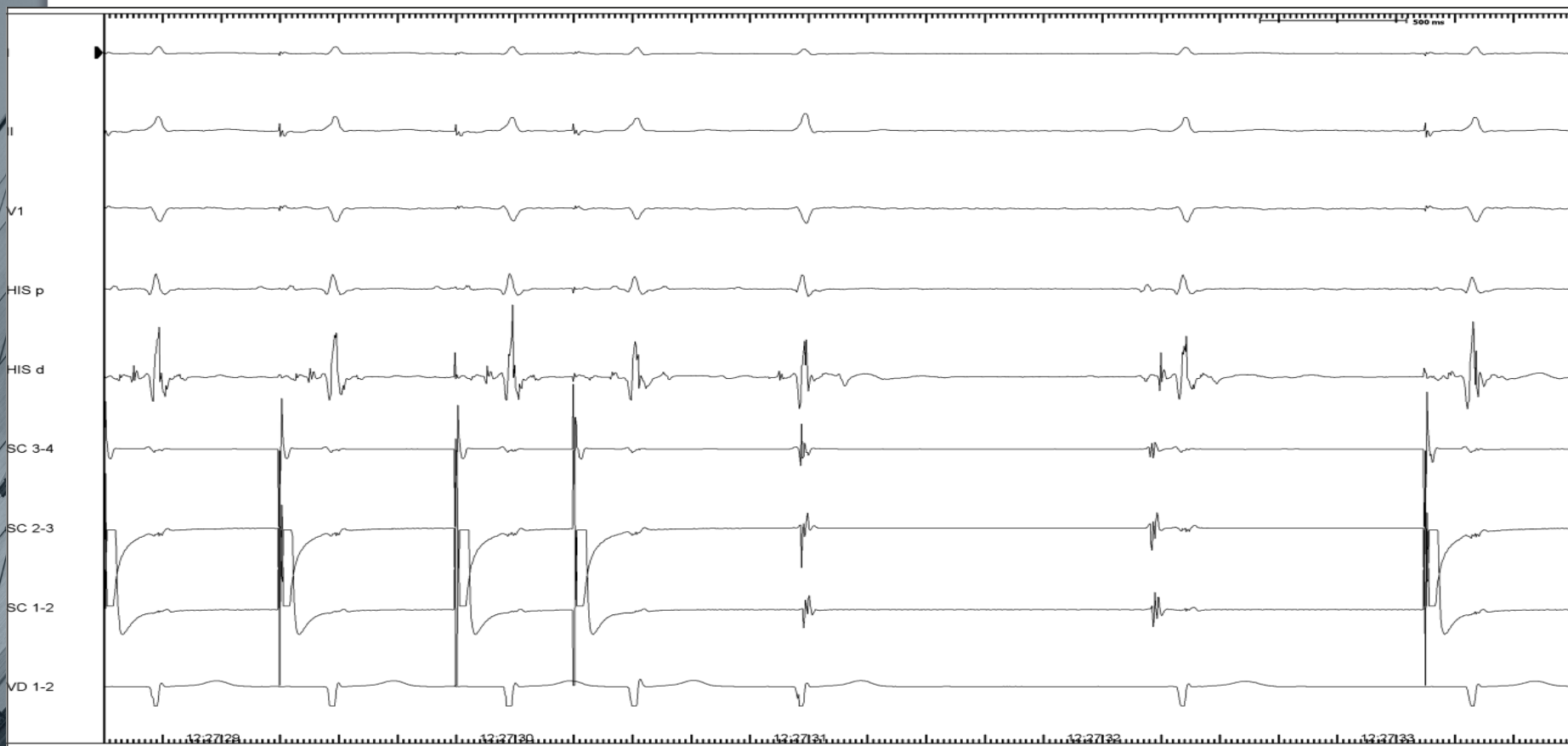

# Double réponse nodale

ADVE





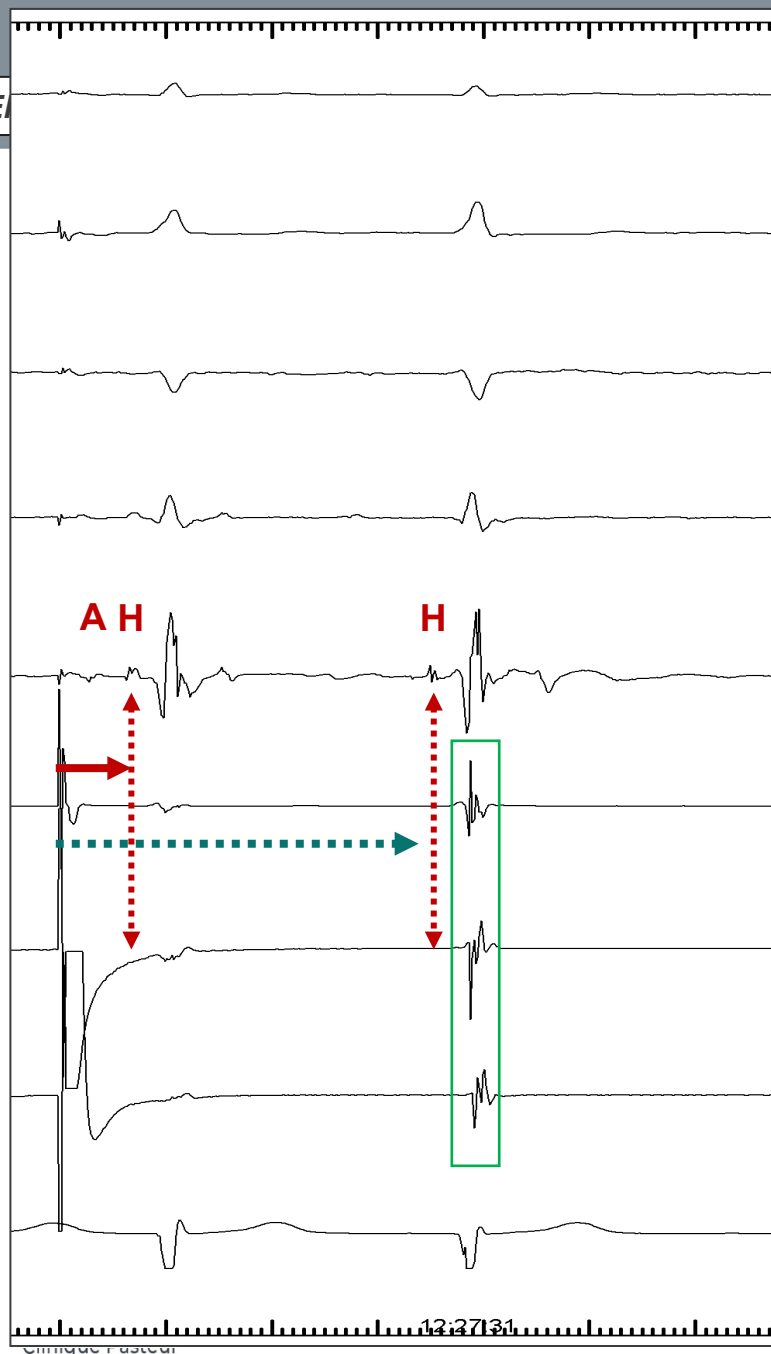

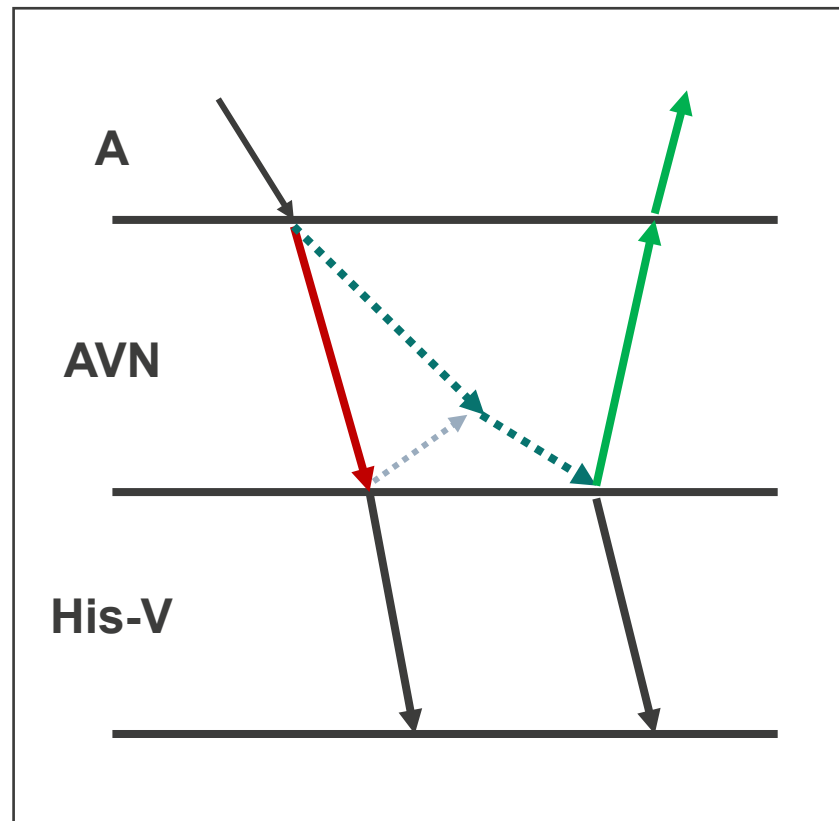

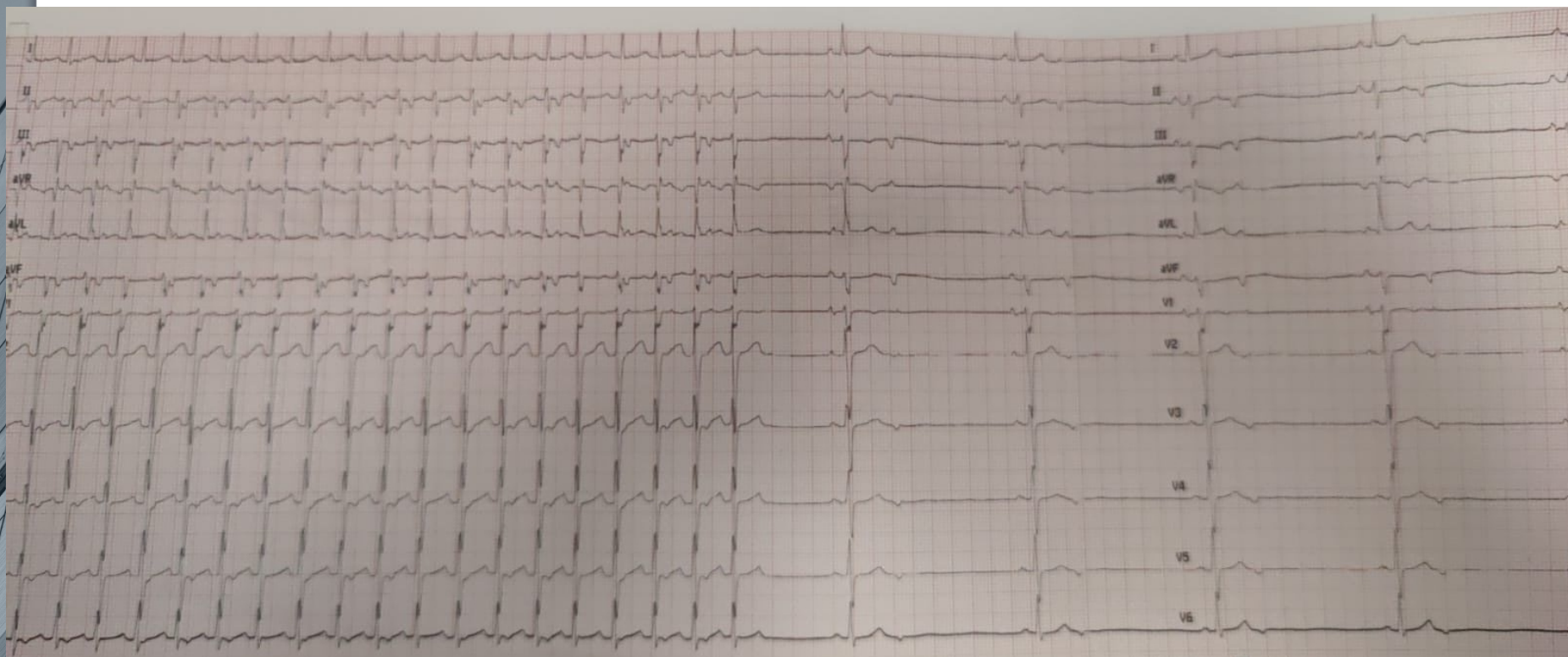

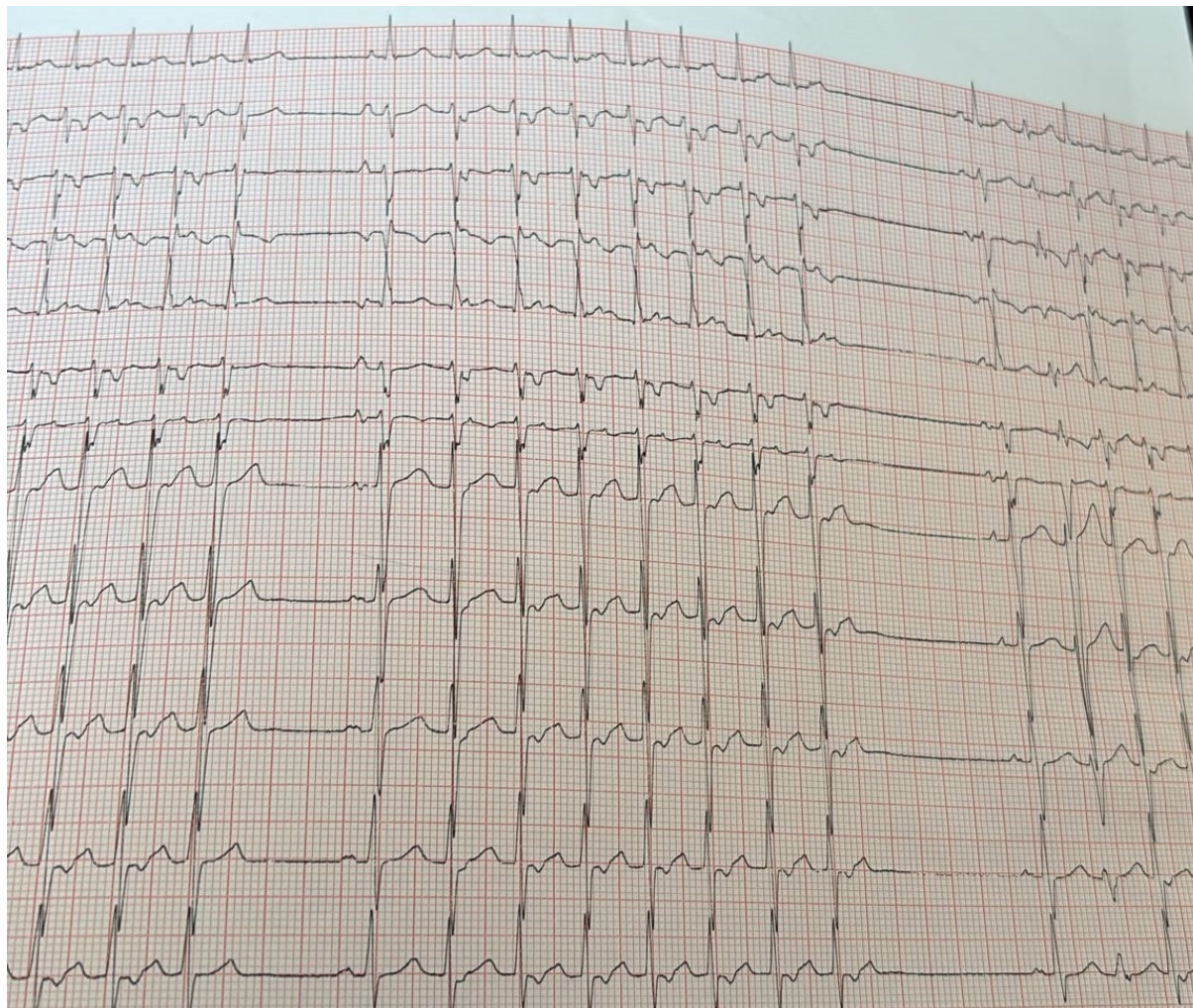

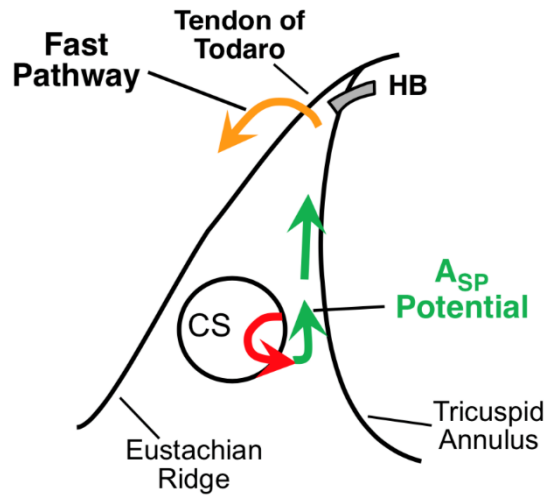

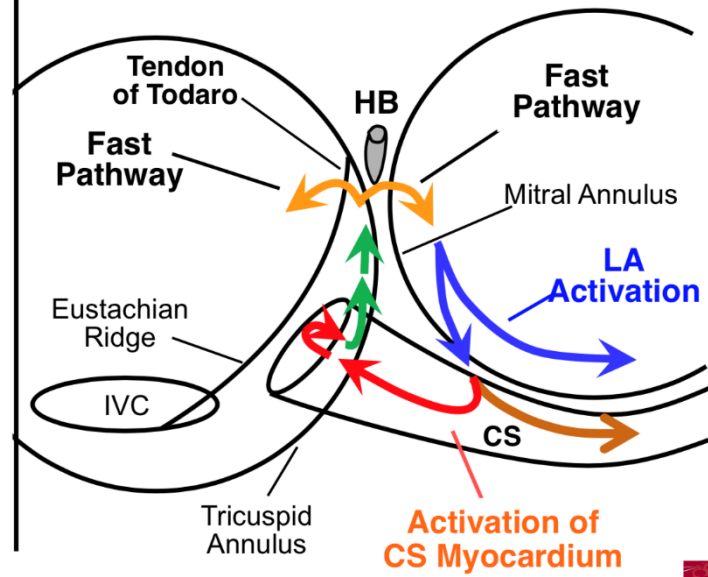

ADRI



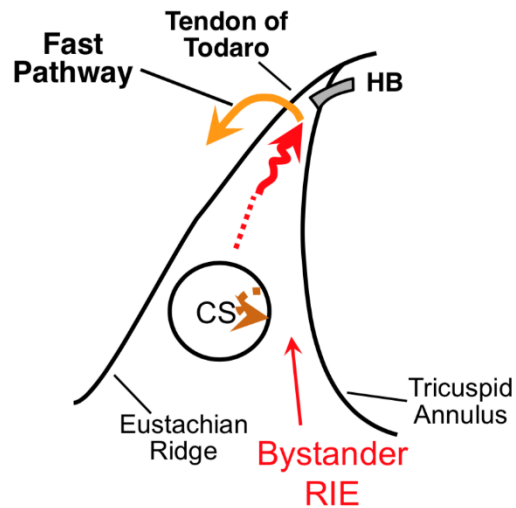

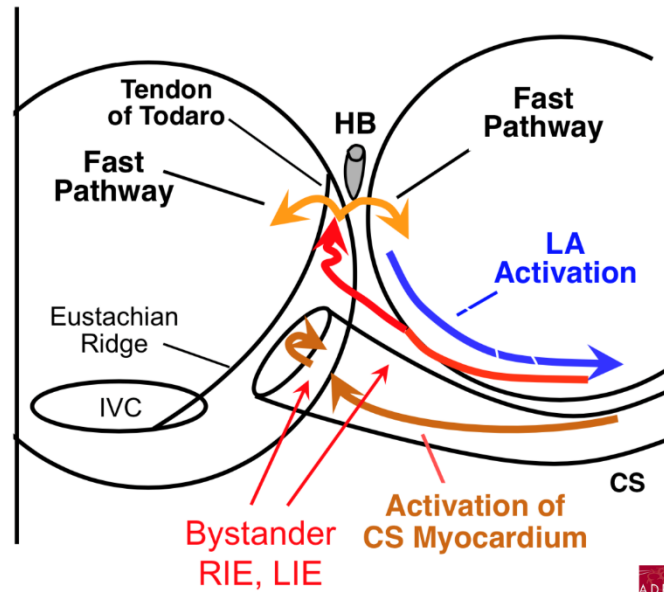

ADRI



